

VALUE ADDED COURSE

DEPARTMENT OF ORAL MEDICINE AND RADIOLOGY

Course Title- Radiograph tracing of a full mouth Intra-Oral Periapical View (IOPA) set

Course details

Target Participants: Third Year winter BDS

Timing : 2:00 pm to 4:00 pm

Theory : 8 Hours

Practical : 8 Hours

Course objective:

This program is aimed towards understanding the normal anatomical structures on intraoral periapical radiographs.

Course outcome:

At the end of program, the participants shall be able to recall, trace and label the normal anatomical structures on intraoral periapical radiographs.

Evaluation System / credits and grading

Multiple Choice Questions (30 Marks)- 30 questions; 1 mark each

Practical (70 Marks)- Radiographic tracings of one set of IOPA films with labelled anatomical landmarks

Total Marks: 100 Marks

Credit certification: 01 (Theory: Half and Practical: Half)



(Dr.D.Gopalakrishnan)

Dean

Dr.D.Y.Patil Dental College & Hospital

Dr.D.Y.Patil Vidyapeeth

(Deemed to be University)

Pimpri, Pune- 411018.

Maharashtra, India



DR. D. Y. PATIL DENTAL COLLEGE & HOSPITAL

DR. D. Y. PATIL VIDYAPEETH, PUNE

(Deemed to be University)

(Accredited by NAAC with a CGPA of 3.64 on a four-point scale at 'A++' Grade)

(An ISO 9001: 2015 Certified University)

Ref. No: DYPDCH/ 1102 /2023

Date: 27/12/2023

CIRCULAR

DEPARTMENT OF ORAL MEDICINE AND RADIOLOGY

The Department of Oral Medicine and Radiology is initiating the **Value Added Course** on “**Radiograph tracing of a full mouth Intra-Oral Periapical View (IOPA) set**”, an IQAC initiative, for 3rd year BDS students (Winter Batch).

Organized by: Department of Oral Medicine and Radiology

Audience: 3rd year BDS (Winter Batch)

Venue: Lecture Hall

Duration: 2 hours

Time: Every Saturday (2pm to 4pm)

The schedule for the course is attached with this circular.

Head of Department

IQAC Co-Ordinator

Dean

Head of Department



Oral Medicine and Radiology
Dr D Y Patil Dental College &
Hospital, Dr D Y Patil Vidyapeeth
Pimpri, Pune-18

(Dr.D.Gopalakrishnan)
Dean

Dr.D.Y.Patil Dental College & Hospital
Dr.D.Y.Patil Vidyapeeth
(Deemed to be University)
Pimpri, Pune- 411018.
Maharashtra, India



DR. D. Y. PATIL DENTAL COLLEGE & HOSPITAL

DR. D. Y. PATIL VIDYAPEETH, PUNE

(Deemed to be University)

(Accredited by NAAC with a CGPA of 3.64 on a four-point scale at 'A++' Grade)

(An ISO 9001: 2015 Certified University)

Ref. No: DYPDCH/1113/ 2024

Date:01/01/2024

DEPARTMENT OF ORAL MEDICINE AND RADIOLOGY

Value Added Course for III-year BDS Winter Batch

"Radiograph Tracing of a Full Mouth Intra-Oral Periapical view (IOPA) set"

Schedule: Every Saturday: 2:00 pm - 4:00 pm

Total hours- 16 hours (Theory:8 hours, Practical:8 hours)

Credit Points: 1

Batch B: 26-50

Sr No.	Date	Staff	Theory	Practical	Duration
1	06/01/2024	Dr Lavanya Pawar	Film and accessories, intraoral techniques, processing	Demonstration on handling of x-ray film and orientation for interpretation and reporting	2 hours
2	13/01/2024	Dr Anuj Maini	Normal Anatomical landmarks of Maxillary Incisor & Canine region	Tracing of IOPA of Maxillary Incisors & Canines	2 hours
3	20/01/2024	Dr Surabhi Ausare	Normal Anatomical landmarks of Maxillary Premolar region	Tracing of IOPA of Maxillary Premolars	2 hours
4	27/01/2024	Dr Trupti Gaikwad	Normal Anatomical landmarks of Maxillary Molar region	Tracing of IOPA of Maxillary Molars	2 hours

Head of Department

DPU

Oral Medicine and Radiology
Dr D Y Patil Dental College &
Hospital, Dr D Y Patil Vidyapeeth
Pimpri, Pune-18

DR. TRUPTI GAIKWAD

(Dr.D.Gopalakrishnan)

Dean

Dr.D.Y.Patil Dental College & Hospital
Dr.D.Y.Patil Vidyapeeth
(Deemed to be University)
Pimpri, Pune- 411018.
Maharashtra, India



DR. D. Y. PATIL DENTAL COLLEGE & HOSPITAL

DR. D. Y. PATIL VIDYAPEETH, PUNE

(Deemed to be University)

(Accredited by NAAC with a CGPA of 3.64 on a four-point scale at 'A++' Grade)

(An ISO 9001: 2015 Certified University)

5	03/02/2024	Dr Sunil Mishra	Normal Anatomical landmarks of Maxillary Third Molar region	Tracing of IOPA of Maxillary third molar	2 hours
6	10/02/2024	Dr Shraddha Jugade	Normal Anatomical landmarks of Mandibular Incisor & Canine region	Tracing of IOPA of Mandibular Incisors & Canines	2 hours
7	17/02/2024	Dr Vaibhavi Raut	Normal Anatomical landmarks of Mandibular Premolar region	Tracing of IOPA of Mandibular Premolars	2 hours
8	24/02/2024	Dr Amita Aditya/Dr Pallavi Channe	Normal Anatomical landmarks of mandibular Molar region	Tracing of IOPA of Mandibular Molars & Third Molar	2 hours

Third-Year In-charge
DR. TRUPTI GAIKWAD

Head of Department

Dean

Head of Department

DPU

Oral Medicine and Radiology
Dr D Y Patil Dental College &
Hospital, Dr D Y Patil Vidyapeeth
Pimpri, Pune-18

(Dr.D.Gopalakrishnan)

Dean

Dr.D.Y.Patil Dental College & Hospital
Dr.D.Y.Patil Vidyapeeth
(Deemed to be University)
Pimpri, Pune- 411018.
Maharashtra, India

VALUE ADDED COURSE TRAINING
DEPARTMENT OF ORAL MEDICINE AND RADIOLOGY
ATTENDANCE (3RD YEAR BDS- WINTER BATCH- 2023-24)

Roll No.	Name of student	Module 1 06/01/2024	Module 2 13/01/2024	Module 3 20/01/2024	Module 4 27/01/2024	Module 5 03/02/2024	Module 6 10/02/2024	Module 7 17/02/2024	Module 8 24/02/2024
08/20	ARDE SHRUSHTI	<i>Arde</i>	<i>Arde</i>	<i>Arde</i>	<i>Arde</i>	<i>Arde</i>	<i>Arde</i>	<i>Arde</i>	<i>Arde</i>
18/20	DUSEJA KHUSHBU	<i>Duseja</i>	<i>Duseja</i>	<i>Duseja</i>	<i>Duseja</i>	<i>Duseja</i>	<i>Duseja</i>	<i>Duseja</i>	<i>Duseja</i>
20/20	ESRAA ABUSAAD AHMED	<i>Esraa</i>	<i>Esraa</i>	<i>Esraa</i>	<i>Esraa</i>	<i>Esraa</i>	<i>Esraa</i>	<i>Esraa</i>	<i>Esraa</i>
45/20	KOLHE GAURI	<i>Kolhe</i>	<i>Kolhe</i>	<i>Kolhe</i>	<i>Kolhe</i>	<i>Kolhe</i>	<i>Kolhe</i>	<i>Kolhe</i>	<i>Kolhe</i>
50/20	KULKARNI VAISHNAVI	<i>Vaishnavi</i>	<i>Vaishnavi</i>	<i>Vaishnavi</i>	<i>Vaishnavi</i>	<i>Vaishnavi</i>	<i>Vaishnavi</i>	<i>Vaishnavi</i>	<i>Vaishnavi</i>
72/20	SAHEJ GUPTA	<i>Sahaj</i>	<i>Sahaj</i>	<i>Sahaj</i>	<i>Sahaj</i>	<i>Sahaj</i>	<i>Sahaj</i>	<i>Sahaj</i>	<i>Sahaj</i>
76/20	SHAMBHAVI RAGHUVANSHI	<i>Shambhavi</i>	<i>Shambhavi</i>	<i>Shambhavi</i>	<i>Shambhavi</i>	<i>Shambhavi</i>	<i>Shambhavi</i>	<i>Shambhavi</i>	<i>Shambhavi</i>
77/20	SHEEBA AKHTAR	<i>Sheeba</i>	<i>Sheeba</i>	<i>Sheeba</i>	<i>Sheeba</i>	<i>Sheeba</i>	<i>Sheeba</i>	<i>Sheeba</i>	<i>Sheeba</i>
99/20	YASH JAYWARTI	<i>Yash</i>	<i>Yash</i>	<i>Yash</i>	<i>Yash</i>	<i>Yash</i>	<i>Yash</i>	<i>Yash</i>	<i>Yash</i>


Dr. Trupti Gaikwad
Dr. Lavanya Pasalkar Pawar
3rd Year incharge
Dept of OMR


(Dr.D.Gopalakrishnan)
Dean
Dr.D.Y.Patil Dental College & Hospital
Dr.D.Y.Patil Vidyapeeth
(Deemed to be University)
Pimpri, Pune- 411018.
Maharashtra, India


Dr. Sunil Mishra
Professor and HOD
Dept. Of OMR

Head of Department
DPU
Oral Medicine and Radiology
Dr D Y Patil Dental College & Hospital, Dr D Y Patil Vidyapeeth
Pimpri, Pune-18

VALUE ADDED COURSE EVALUATION

MAX. MARKS- 30 MARKS

DURATION: 30 MINS

* Indicates required question

1. Identify the landmark marked on the first molar *

1 point



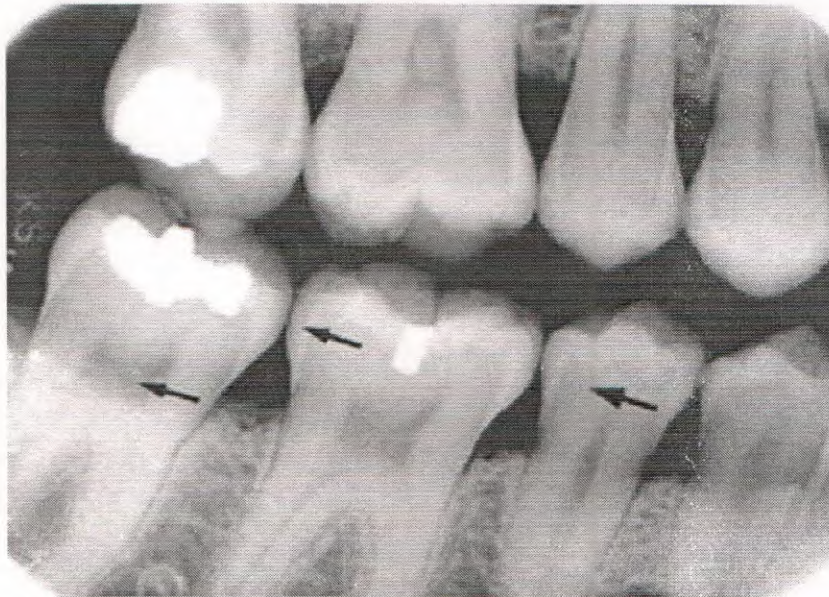

Mark only one oval.

- ☐ Enamel
- ☐ Dentin
- ☐ Pulp
- ☐ Restoration


(Dr.D.Gopalakrishnan)
Dean
Dr.D.Y.Patil Dental College & Hospital
Dr.D.Y.Patil Vidyapeeth
(Deemed to be University)
Pimpri, Pune- 411018,
Maharashtra, India

2. Identify the landmark marked on the second premolar *

1 point



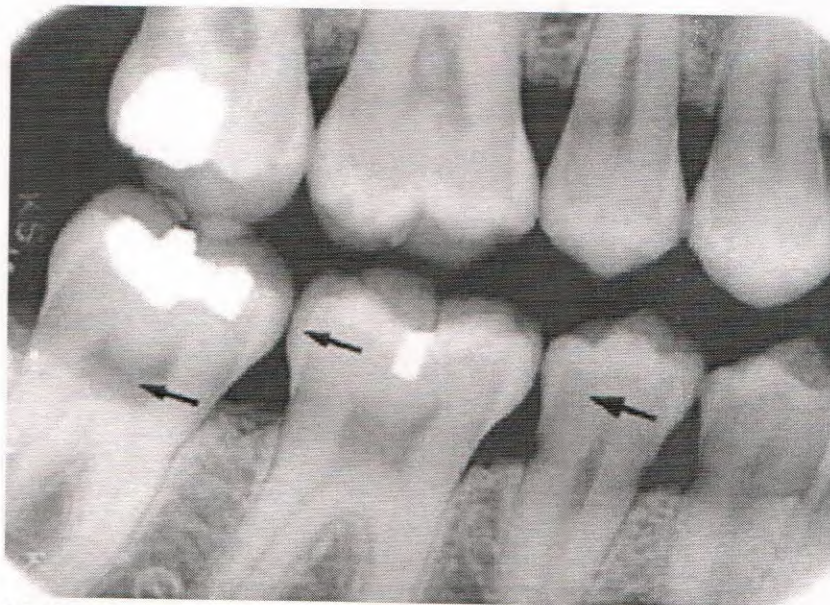

Mark only one oval.

- ☐ Enamel
- ☐ Dentin
- ☐ Pulp
- ☐ Restoration


(Dr.D.Gopalakrishnan)
Dean
Dr.D.Y.Patil Dental College & Hospital
Dr.D.Y.Patil Vidyapeeth
(Deemed to be University)
Pimpri, Pune- 411018.
Maharashtra, India

3. Identify the landmark marked by white arrow *

1 point



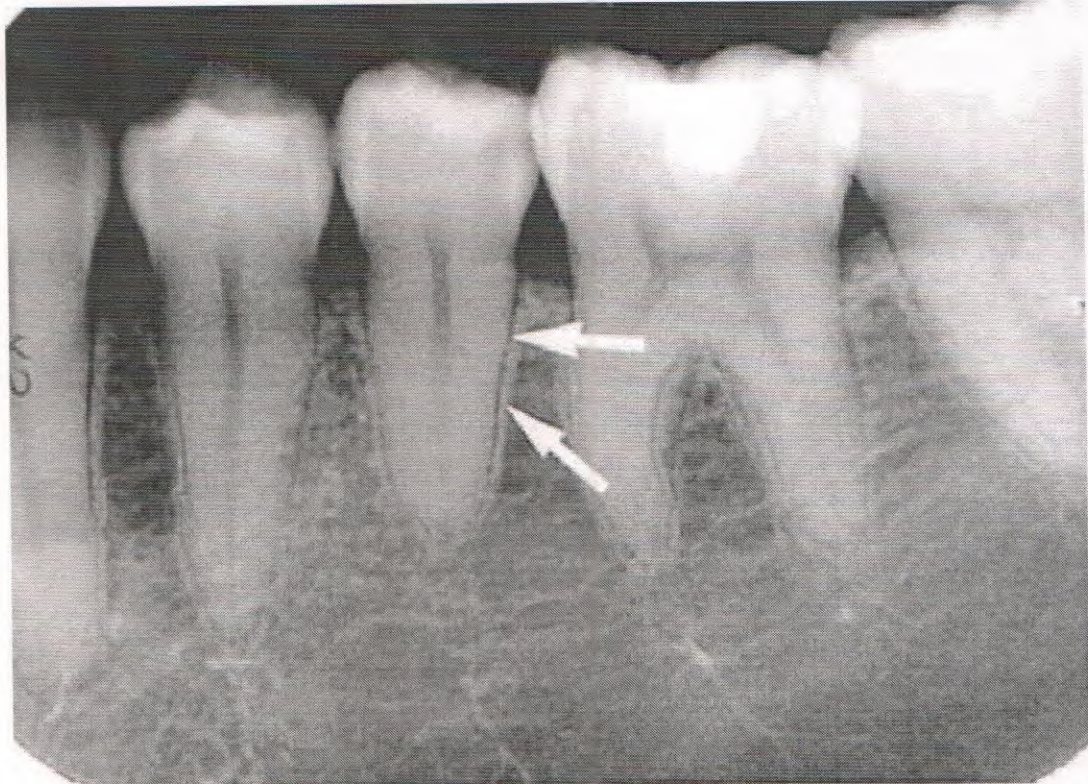

Mark only one oval.

- ☐ Bone marrow
- ☐ Trabeculae
- ☐ Lamina Dura
- ☐ Osteosclerosis



(Dr.D.Gopalakrishnan)

Dean

Dr.D.Y.Patil Dental College & Hospital

Dr.D.Y.Patil Vidyapeeth

(Deemed to be University)

Pimpri, Pune- 411018.

Maharashtra, India

4. Identify the landmark marked by black arrow *

1 point

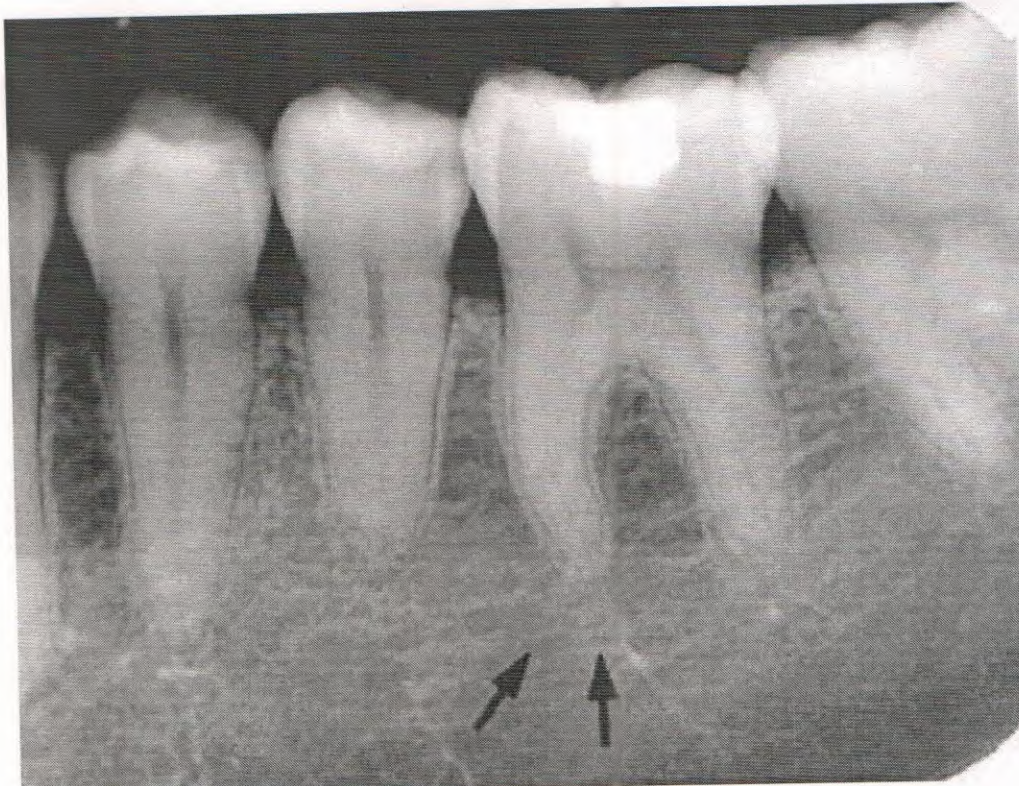

Mark only one oval.

- ☐ Inferior cortical margin
- ☐ Trabecular pattern of bone
- ☐ Inferior alveolar nerve canal
- ☐ Lamina Dura


(Dr.D.Gopalakrishnan)
Dean
Dr.D.Y.Patil Dental College & Hospital
Dr.D.Y.Patil Vidyapeeth
(Deemed to be University)
Pimpri, Pune- 411018.
Maharashtra, India

5. Identify the landmark marked by white arrow *



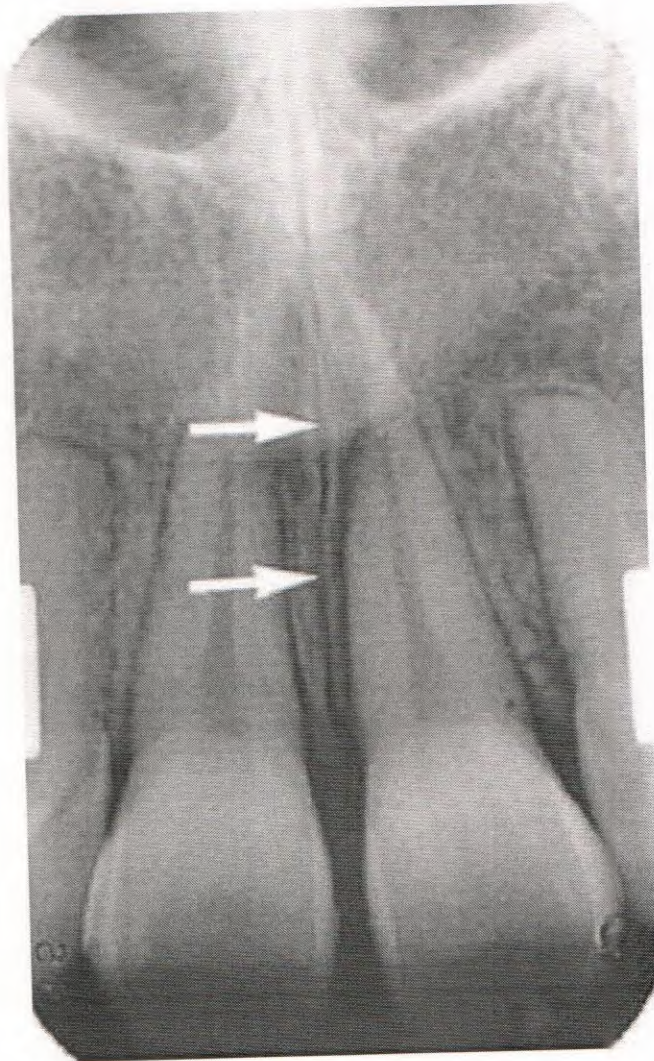

Mark only one oval.

- ☐ Intermaxillary suture
- ☐ Nutrient Canal
- ☐ Lamina Dura
- ☐ Tooth socket margin

(Dr.D.Gopalakrishnan)

Dean

Dr.D.Y.Patil Dental College & Hospital
Dr.D.Y.Patil Vidyapeeth
(Deemed to be University)
Pimpri, Pune- 411018.
Maharashtra, India

6. Identify the landmark marked by black arrow *

1 point



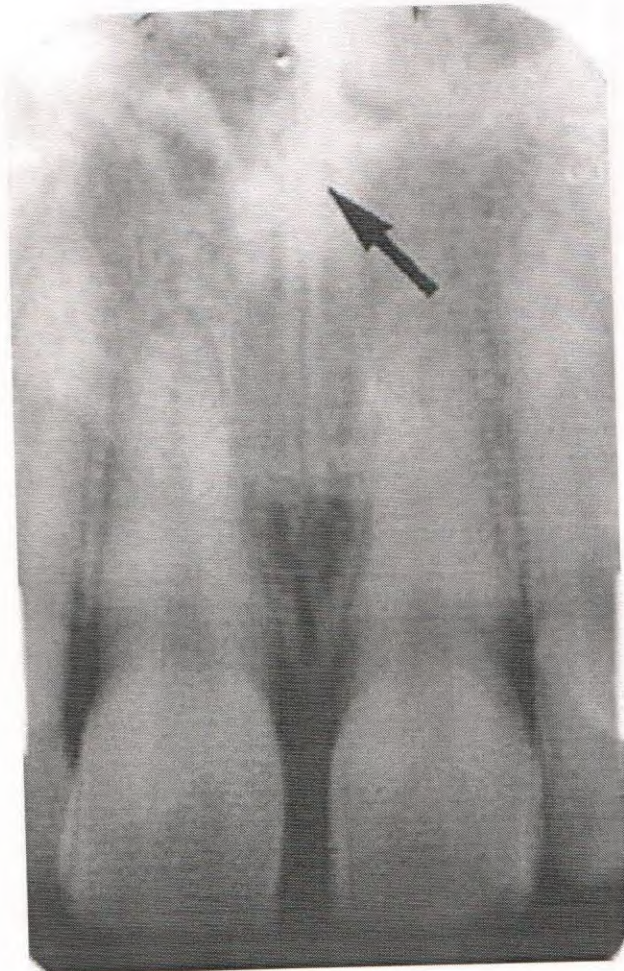

Mark only one oval.

- ☐ Intermaxillary suture
- ☐ Lamina Dura
- ☐ Anterior nasal spine
- ☐ Y line of Ennis


(Dr.D.Gopalakrishnan)
Dean
Dr.D.Y.Patil Dental College & Hospital
Dr.D.Y.Patil Vidyapeeth
(Deemed to be University)
Pimpri, Pune- 411018.
Maharashtra, India

7. Identify the landmark marked by black arrow *

1 point



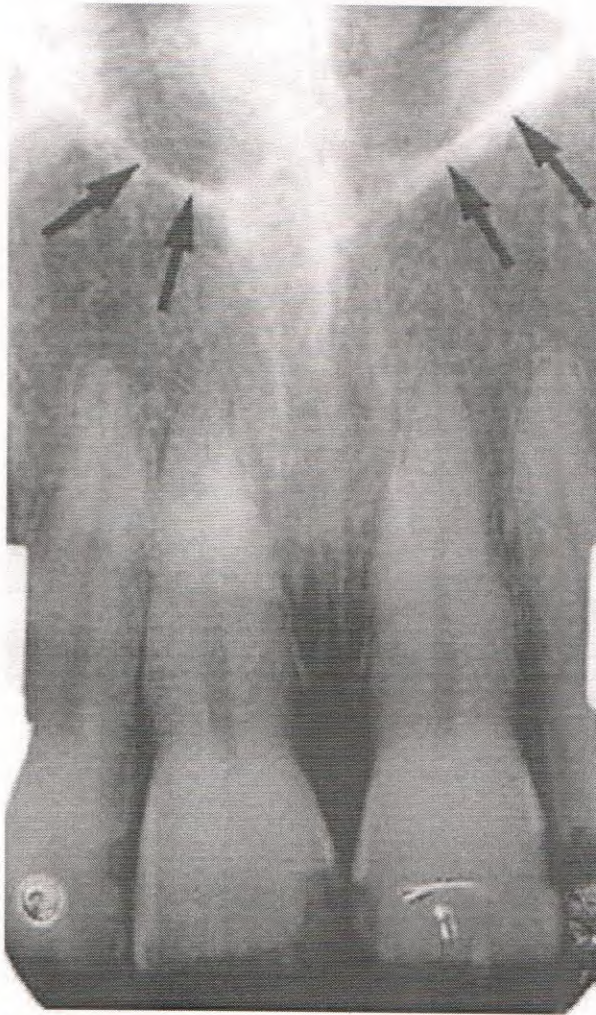

Mark only one oval.

- ☐ Intermaxillary suture
- ☐ Anterior floor of the nasal aperture
- ☐ Anterior nasal spine
- ☐ Y line of Ennis


(Dr.D.Gopalakrishnan)
Dean
Dr.D.Y.Patil Dental College & Hospital
Dr.D.Y.Patil Vidyapeeth
(Deemed to be University)
Pimpri, Pune- 411018.
Maharashtra, India

8. Identify the landmark marked by black arrow *



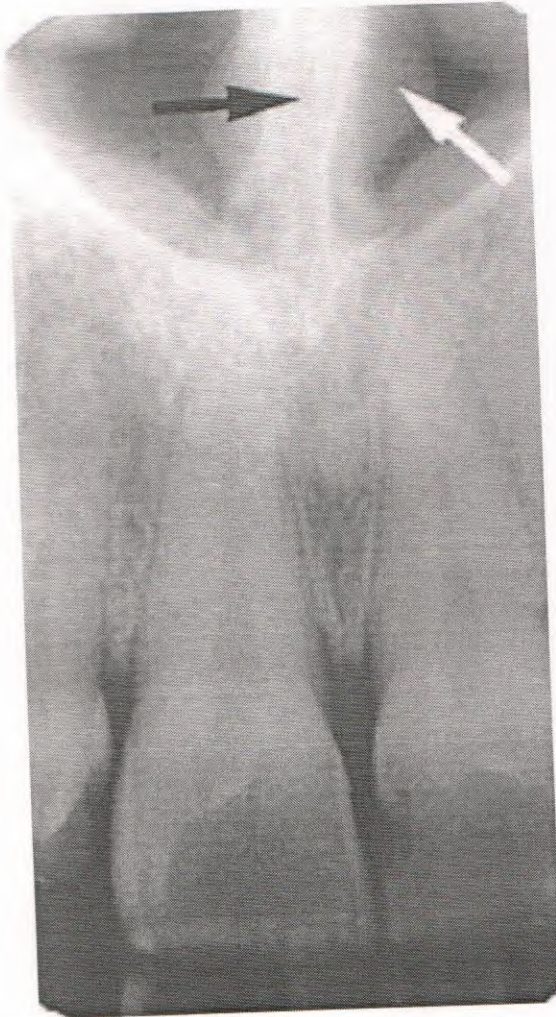

Mark only one oval.

- ☐ Intermaxillary suture
- ☐ Anterior floor of the nasal aperture
- ☐ Nasal Mucosa
- ☐ Nasal Septum


(Dr.D.Gopalakrishnan)
Dean
Dr.D.Y.Patil Dental College & Hospital
Dr.D.Y.Patil Vidyapeeth
(Deemed to be University)
Pimpri, Pune- 411018.
Maharashtra, India



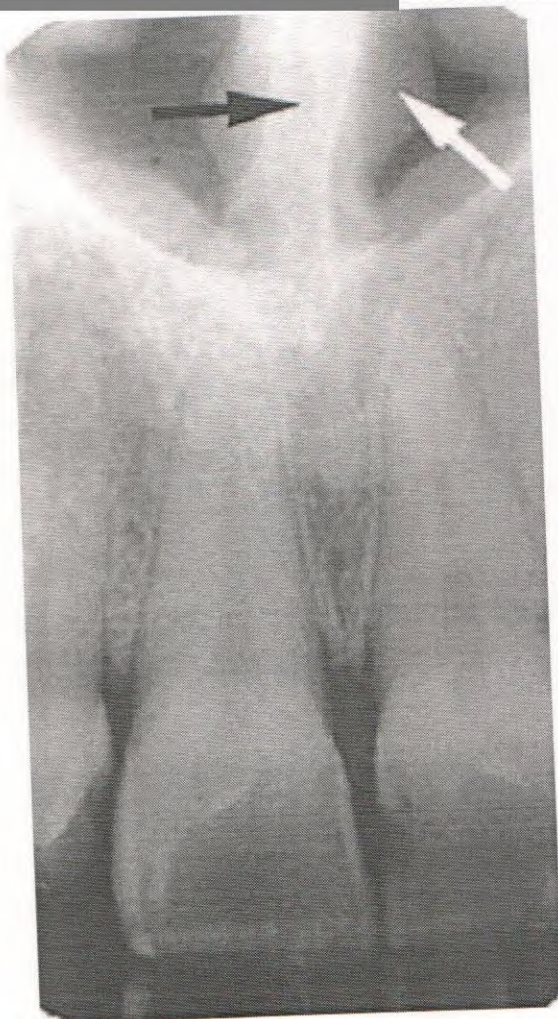

Mark only one oval.

- ☐ Intermaxillary suture
- ☐ Anterior floor of the nasal aperture
- ☐ Nasal Mucosa
- ☐ Nasal Septum

(Dr.D.Gopalakrishnan)
Dean
Dr.D.Y.Patil Dental College & Hospital
Dr.D.Y.Patil Vidyapeeth
(Deemed to be University)
Pimpri, Pune- 411018.
Maharashtra, India

10. Identify the landmark marked by white arrow *

1 point



Mark only one oval.

- ☐ Intermaxillary suture
- ☐ Anterior floor of the nasal aperture
- ☐ Nasolabial fold
- ☐ Nasal Septum

(Dr.D.Gopalakrishnan)

Dean

Dr.D.Y.Patil Dental College & Hospital

Dr.D.Y.Patil Vidyapeeth

(Deemed to be University)

Pimpri, Pune- 411018.

Maharashtra, India

11. Identify the landmark marked by white arrow *

1 point



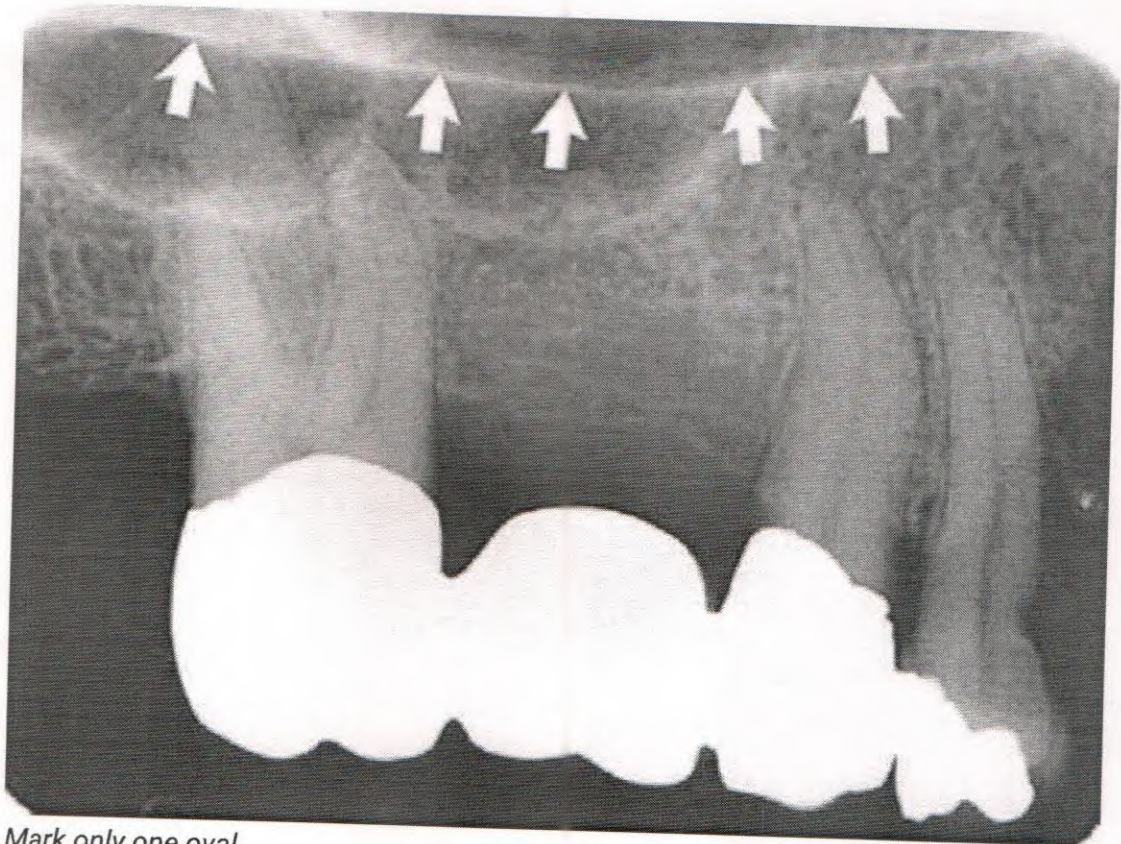

Mark only one oval.

- ☐ Floor of maxillary sinus
- ☐ Floor of the nasal aperture
- ☐ Zygomatic process of maxilla
- ☐ Zygomatic arch


(Dr.D.Gopalakrishnan)

Dean
Dr.D.Y.Patil Dental College & Hospital
Dr.D.Y.Patil Vidyapeeth
(Deemed to be University)
Pimpri, Pune- 411018.
Maharashtra, India

12. Identify the landmark marked by white arrow *

1 point



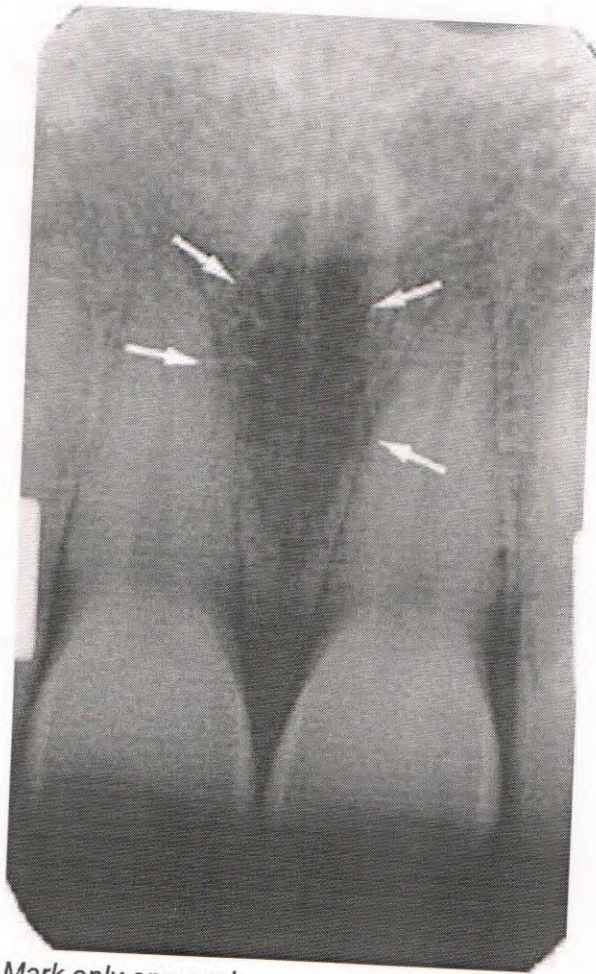

Mark only one oval.

- ☐ Intermassillary suture
- ☐ Incisive foramen
- ☐ Nasal Septum
- ☐ Nutrient canal

(Dr.D.Gopalakrishnan)

Dean

Dr.D.Y.Patil Dental College & Hospital

Dr.D.Y.Patil Vidyapeeth

(Deemed to be University)

Pimpri, Pune- 411018.

Maharashtra, India

13. Identify the landmark marked by white arrow *

1 point



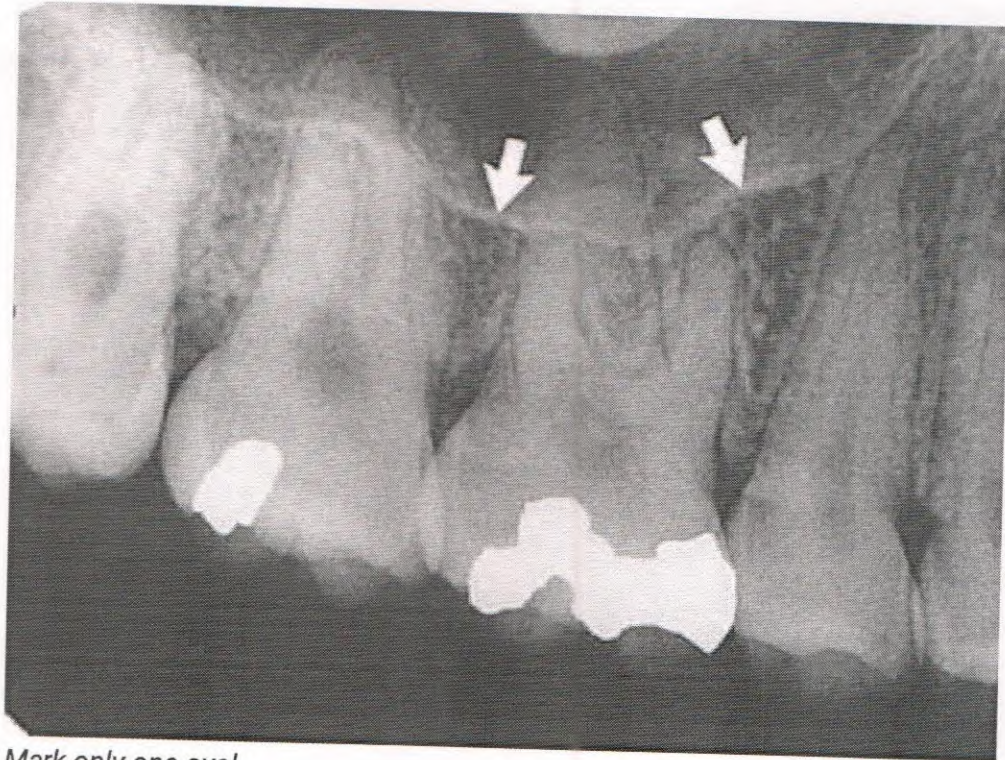

Mark only one oval.

- ☐ Floor of maxillary sinus
- ☐ Floor of the nasal aperture
- ☐ Zygomatic process of the maxilla
- ☐ Pterygoid plates


(Dr.D.Gopalakrishnan)
Dean
Dr.D.Y.Patil Dental College & Hospital
Dr.D.Y.Patil Vidyapeeth
(Deemed to be University)
Pimpri, Pune- 411016.
Maharashtra, India

14. Identify the landmark marked by white arrow *

1 point



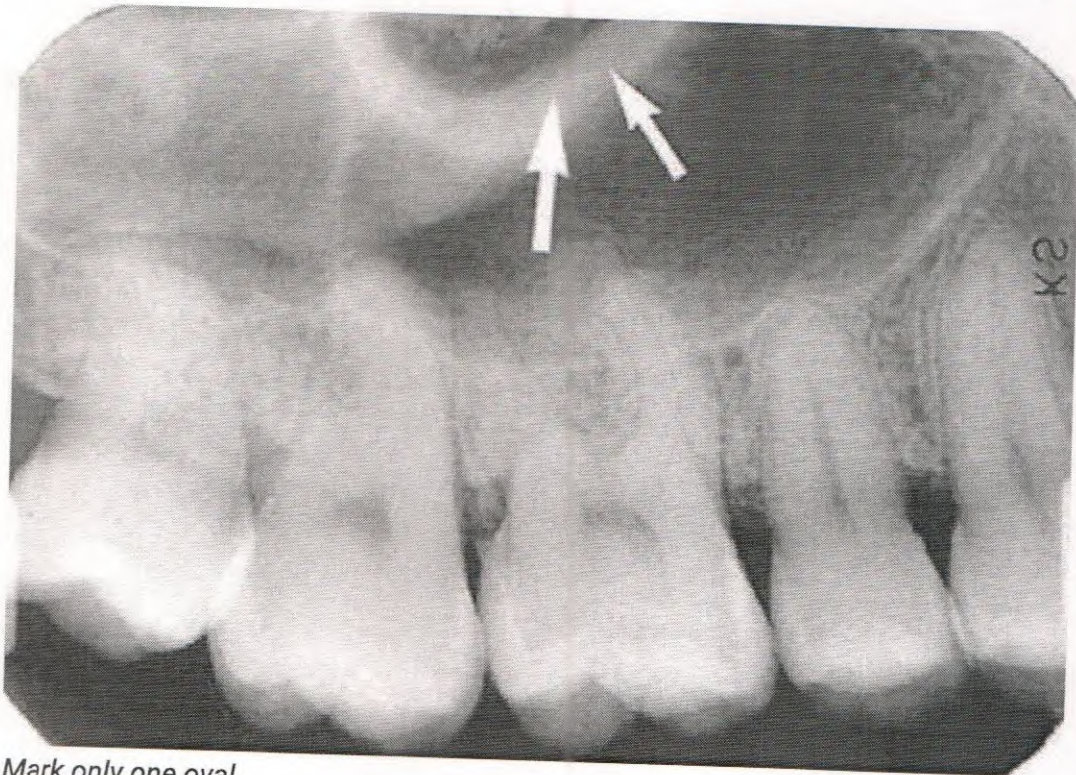

Mark only one oval.

- ☐ Floor of maxillary sinus
- ☐ Floor of the nasal aperture
- ☐ Zygomatic process of the maxilla
- ☐ Bony nodule

(Dr.D.Gopalakrishnan)

Dean

Dr.D.Y.Patil Dental College & Hospital
Dr.D.Y.Patil Vidyapeeth
(Deemed to be University)
Pimpri, Pune- 411018,
Maharashtra, India

15. Identify the landmark marked by black arrow *

1 point



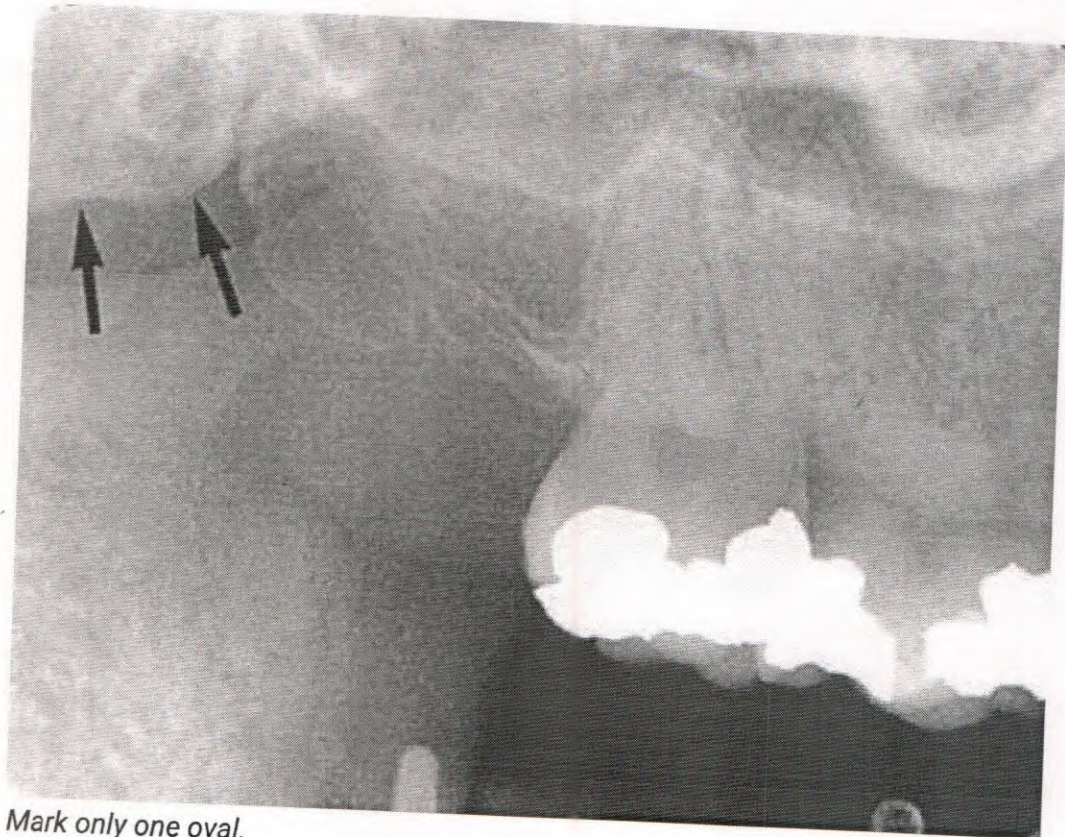

Mark only one oval.

- ☐ Floor of maxillary sinus
- ☐ Zygomatic process of the maxilla
- ☐ Floor of the nasal aperture
- ☐ Pterygoid plates


(Dr.D.Gopalakrishnan)
Dean
Dr.D.Y.Patil Dental College & Hospital
Dr.D.Y.Patil Vidyapeeth
(Deemed to be University)
Pimpri, Pune- 411018.
Maharashtra, India

16. Identify the landmark marked by white arrow *

1 point



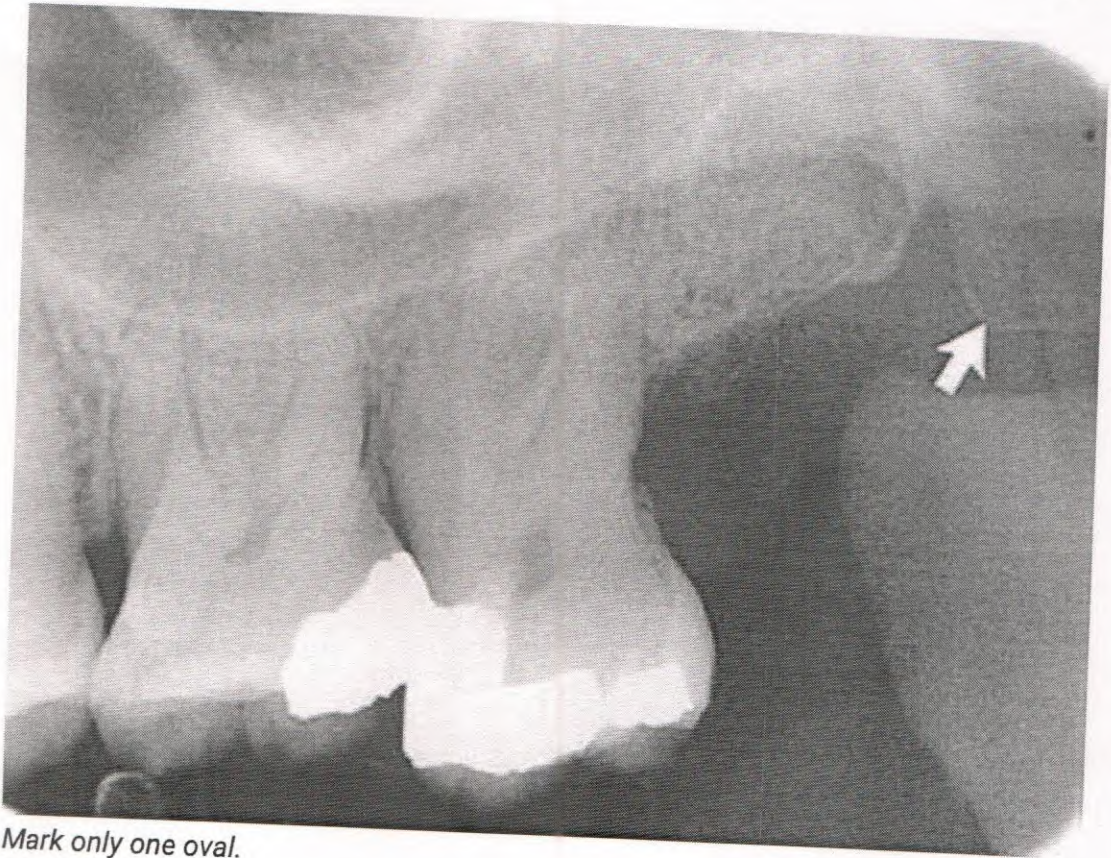

Mark only one oval.

- ☐ Floor of maxillary sinus
- ☐ Zygomatic process of the maxilla
- ☐ Hamular process
- ☐ Pterygoid plates


(Dr.D.Gopalakrishnan)

Dean
Dr.D.Y.Patil Dental College & Hospital
Dr.D.Y.Patil Vidyapeeth
(Deemed to be University)
Pimpri, Pune- 411018.
Maharashtra, India

17. Identify the landmark marked by black arrow *

1 point



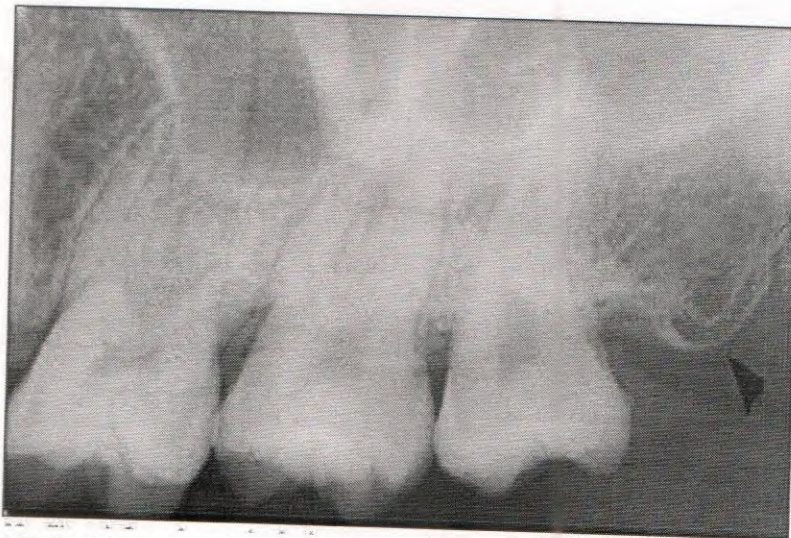

Mark only one oval.

- ☐ Maxillary tuberosity
- ☐ Zygomatic process of the maxilla
- ☐ Hamular process
- ☐ Pterygoid plates


(Dr.D.Gopalakrishnan)
Dean

Dr.D.Y.Patil Dental College & Hospital
Dr.D.Y.Patil Vidyapeeth
(Deemed to be University)
Pimpri, Pune- 411018.
Maharashtra, India

18. Identify the landmark marked by black arrow *

1 point



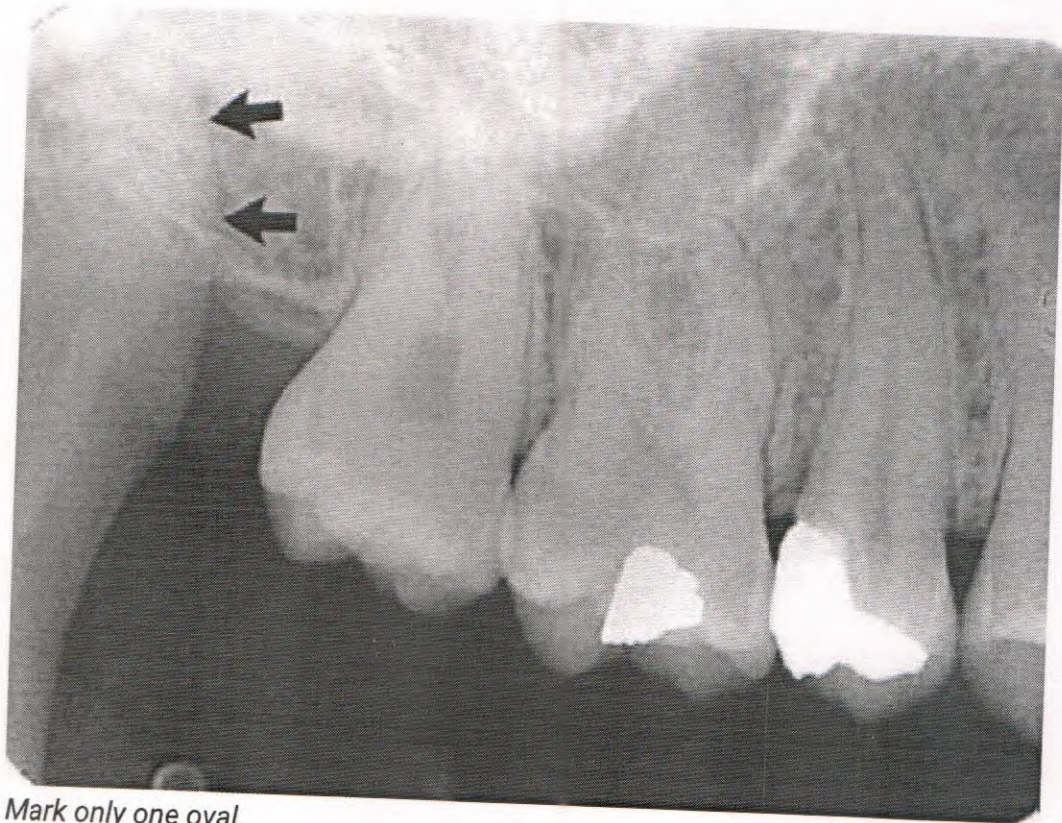

Mark only one oval.

- ☐ Coronoid process of the mandible
- ☐ Zygomatic process of the maxilla
- ☐ Hamular process
- ☐ Pterygoid plates

(Dr.D.Gopalakrishnan)

Dean

Dr.D.Y.Patil Dental College & Hospital

Dr.D.Y.Patil Vidyapeeth

(Deemed to be University)

Pimpri, Pune- 411018,

Maharashtra, India

19. Identify the landmark marked by white arrow *

1 point



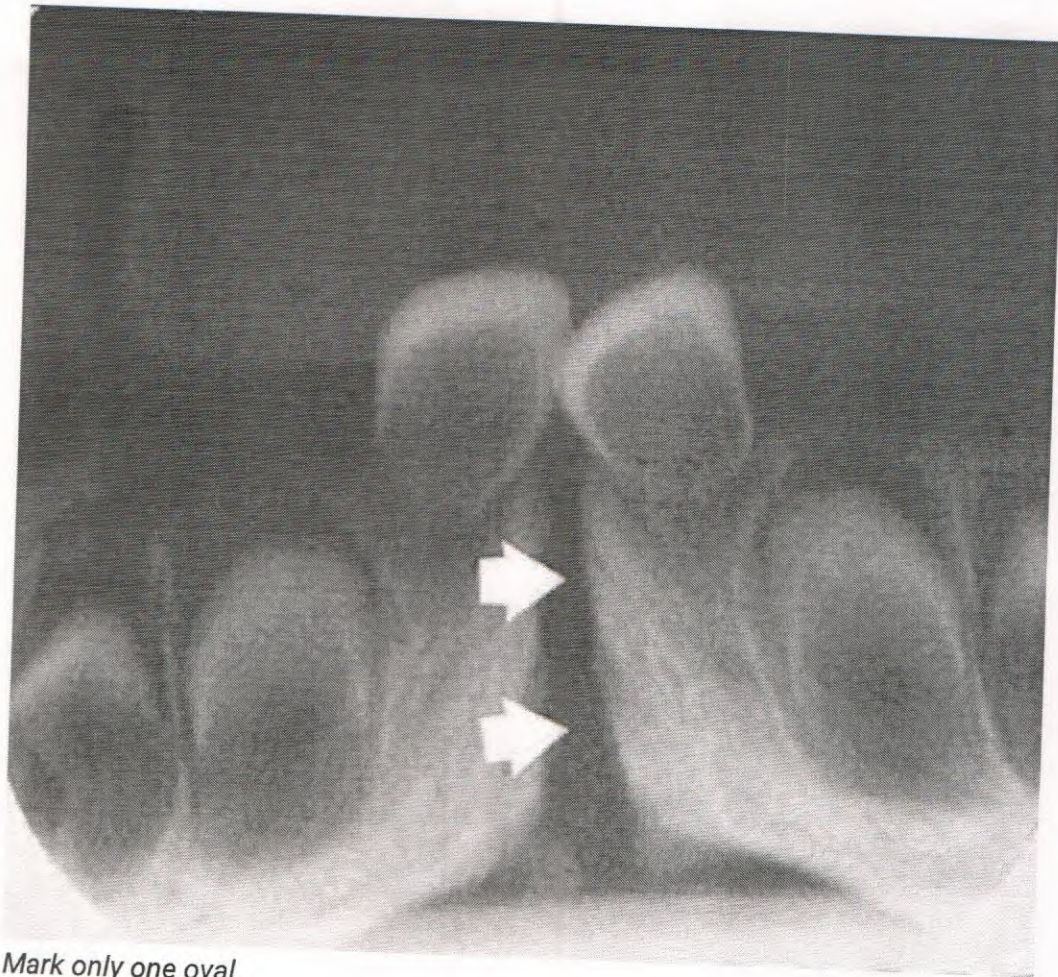

Mark only one oval.

- ☐ Mandibular symphysis
- ☐ Intermaxillary suture
- ☐ Genial tubercles
- ☐ Lingual foramen


(Dr.D.Gopalakrishnan)
Dean

Dr.D.Y.Patil Dental College & Hospital
Dr.D.Y.Patil Vidyapeeth
(Deemed to be University)
Pimpri, Pune- 411018.
Maharashtra, India

20. Identify the landmark marked by black arrow *

1 point



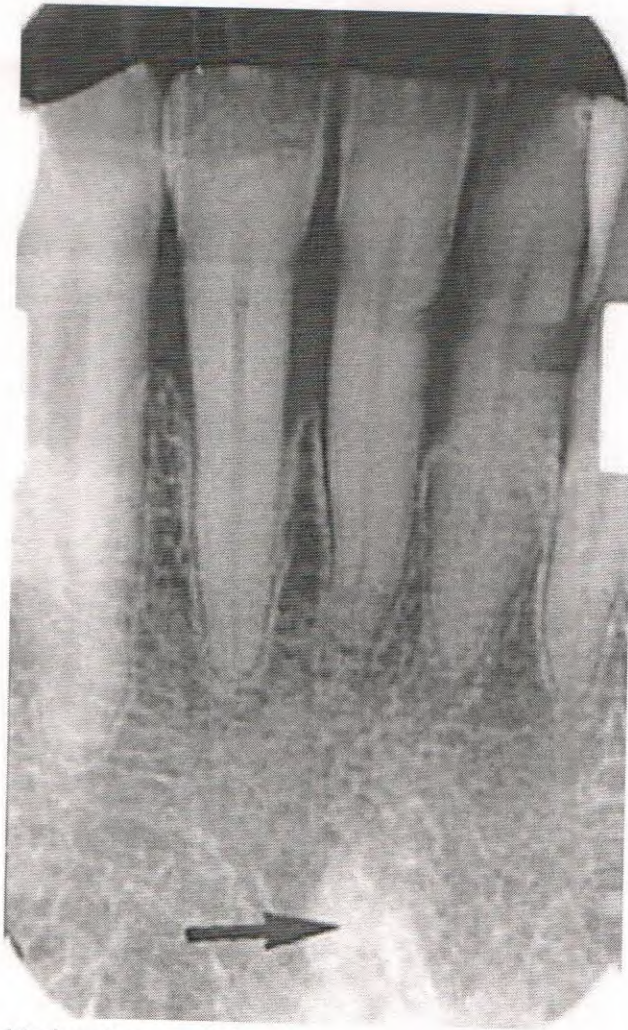

Mark only one oval.

- ☐ Mandibular symphysis
- ☐ Intermaxillary suture
- ☐ Genial tubercles
- ☐ Lingual foramen


(Dr.D.Gopalakrishnan)

Dean

Dr.D.Y.Patil Dental College & Hospital
Dr.D.Y.Patil Vidyapeeth
(Deemed to be University)
Pimpri, Pune- 411018.
Maharashtra, India

21. Identify the landmark marked by black arrow *

1 point



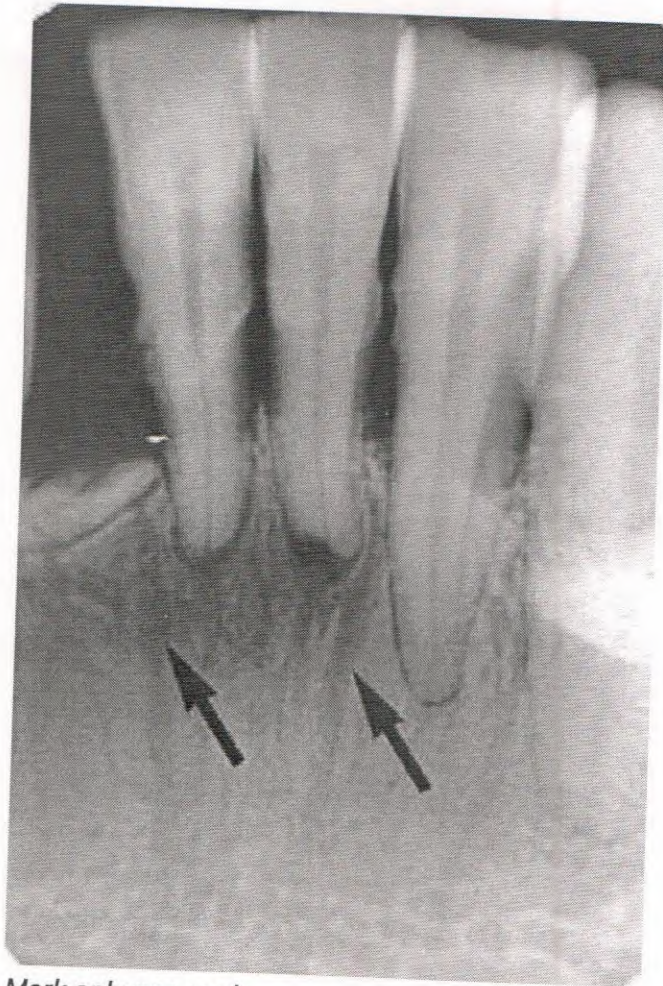

Mark only one oval.

- ☐ Mandibular symphysis
- ☐ Nutrient Canals
- ☐ Genial tubercles
- ☐ Lingual foramens


(Dr.D.Gopalakrishnan)

Dean
Dr.D.Y.Patil Dental College & Hosp.
Dr.D.Y.Patil Vidyapeeth
(Deemed to be University)
Pimpri, Pune- 411018.
Maharashtra, India

22. Identify the landmark marked by white arrow *

1 point



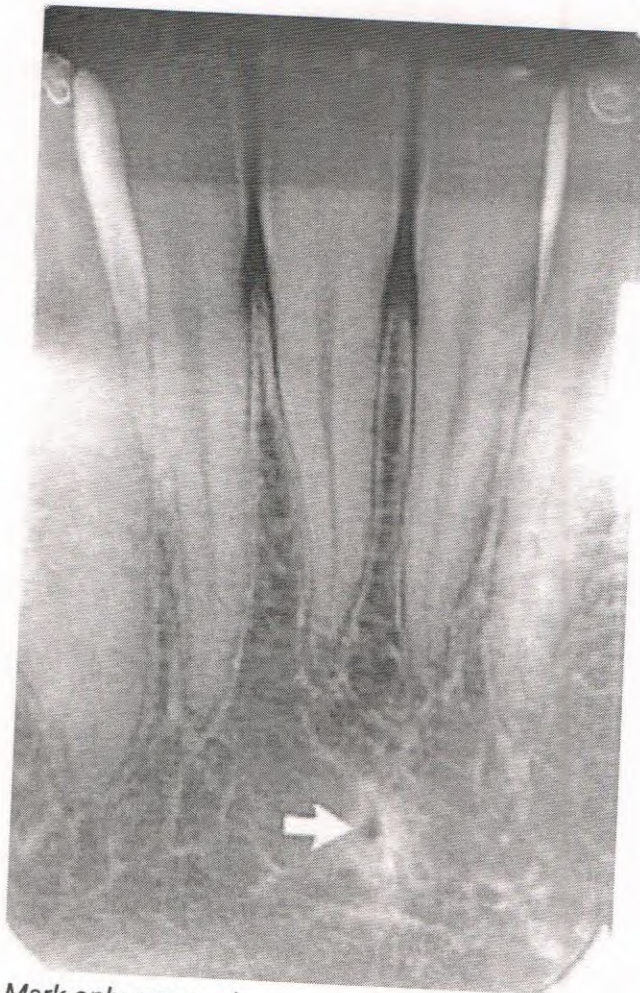

Mark only one oval.

- ☐ Mandibular symphysis
- ☐ Intermaxillary suture
- ☐ Genial tubercles
- ☐ Lingual foramen

(Dr.D.Gopalakrishnan)
Dean
Dr.D.Y.Patil Dental College & Hospital
Dr.D.Y.Patil Vidyapeeth
(Deemed to be University)
Pimpri, Pune- 411018.
Maharashtra, India

23. Identify the landmark marked by white arrow *

1 point



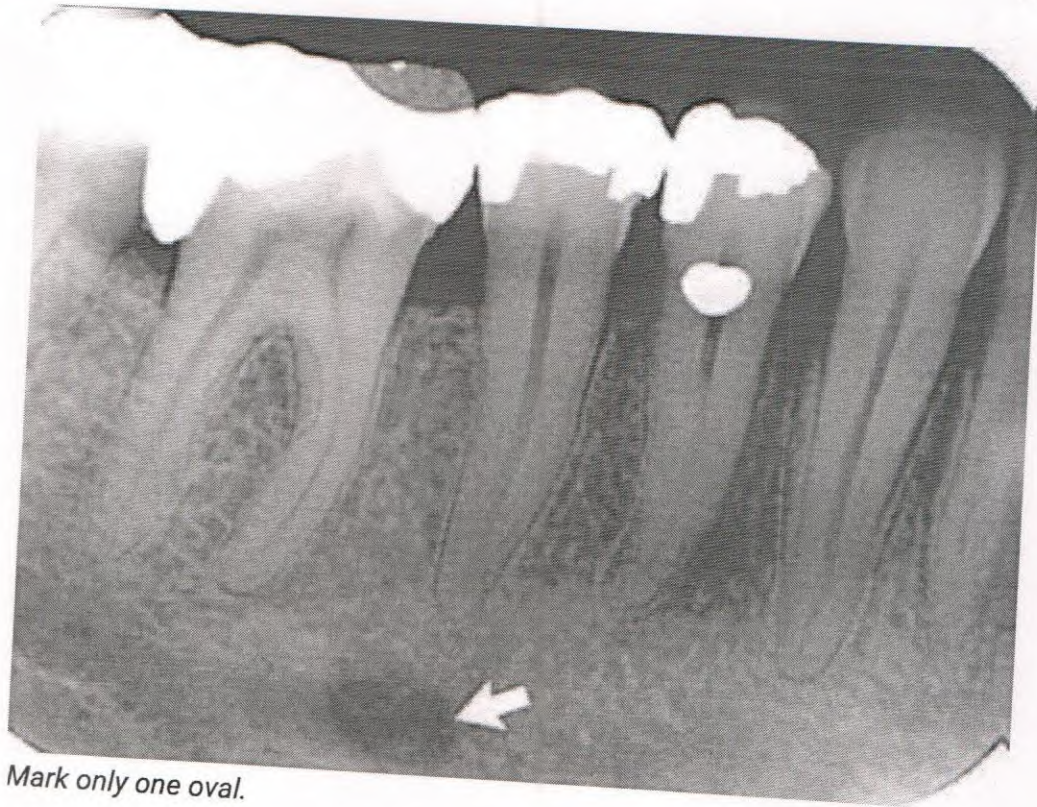

Mark only one oval.

- ☐ Mental foramen
- ☐ Mandibular canal
- ☐ Lingual Foramen
- ☐ Bone Marrow

Dr. D. Y. Patil
(Dr.D.Gopalakrishnan)

Dean

Dr.D.Y.Patil Dental College & Hospital
Dr.D.Y.Patil Vidyapeeth
(Deemed to be University)
Pimpri, Pune- 411018,
Maharashtra, India

24. Identify the landmark marked by white arrow *

1 point



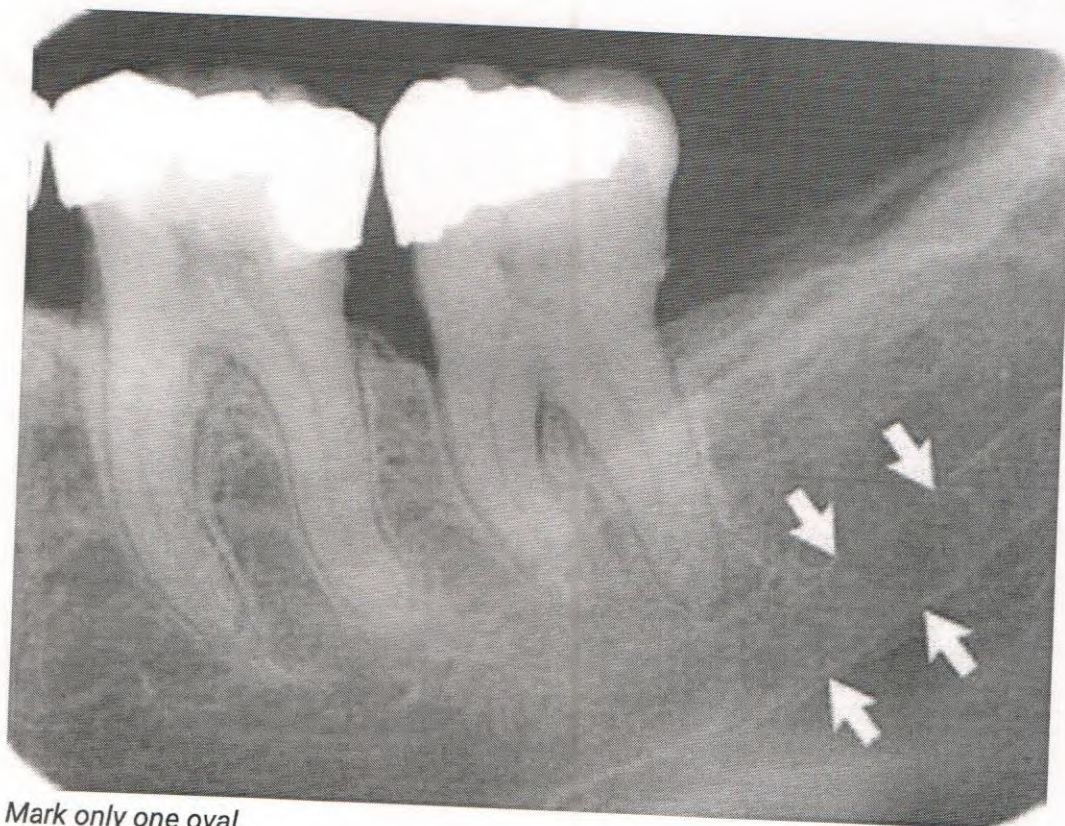

Mark only one oval.

- ☐ Mental foramen
- ☐ Mandibular canal
- ☐ Lingual Foramen
- ☐ Mylohyoid ridge

(Dr.D.Gopalakrishnan)

Dean

Dr.D.Y.Patil Dental College & Hospital

Dr.D.Y.Patil Vidyapeeth

(Deemed to be University)

Pimpri, Pune- 411018,

Maharashtra, India

25. Identify the landmark marked by white arrow *

1 point



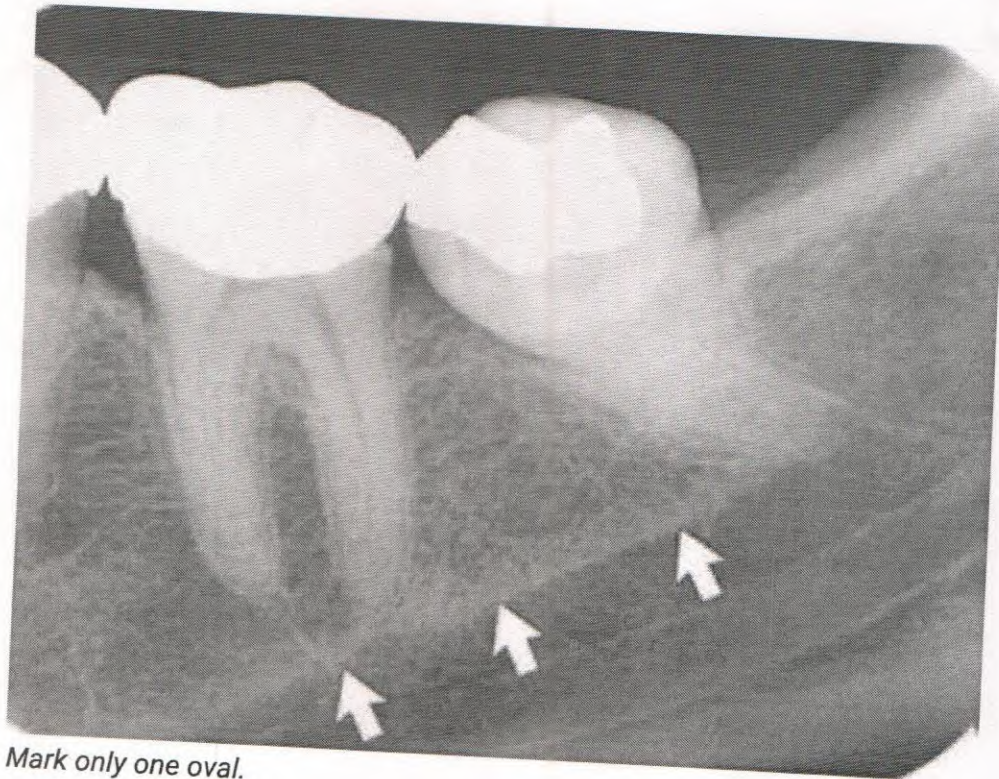

Mark only one oval.

- ☐ Mental foramen
- ☐ Mandibular canal
- ☐ Lingual Foramen
- ☐ Mylohyoid ridge


(Dr.D.Gopalakrishnan)

Dean

Dr.D.Y.Patil Dental College & Hospital

Dr.D.Y.Patil Vidyapeeth
(Deemed to be University)

Pimpri, Pune- 411018,
Maharashtra, India

26. Identify the landmark marked by black arrow *

1 point



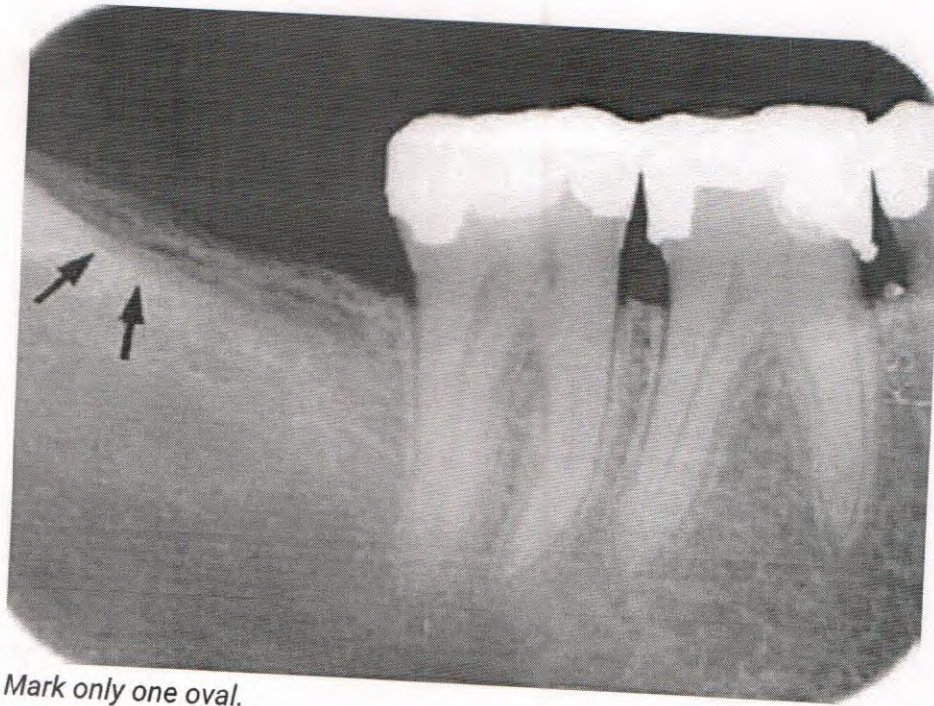

Mark only one oval.

- ☐ Anterior border of ramus
- ☐ Mandibular canal
- ☐ External oblique ridge
- ☐ Mylohyoid ridge


(Dr.D.Gopalakrishnan)

Dean
Dr.D.Y.Patil Dental College & Hospital
Dr.D.Y.Patil Vidyapeeth
(Deemed to be University)
Pimpri, Pune- 411018.
Maharashtra, India

27. Identify the landmark marked by black arrow *

1 point



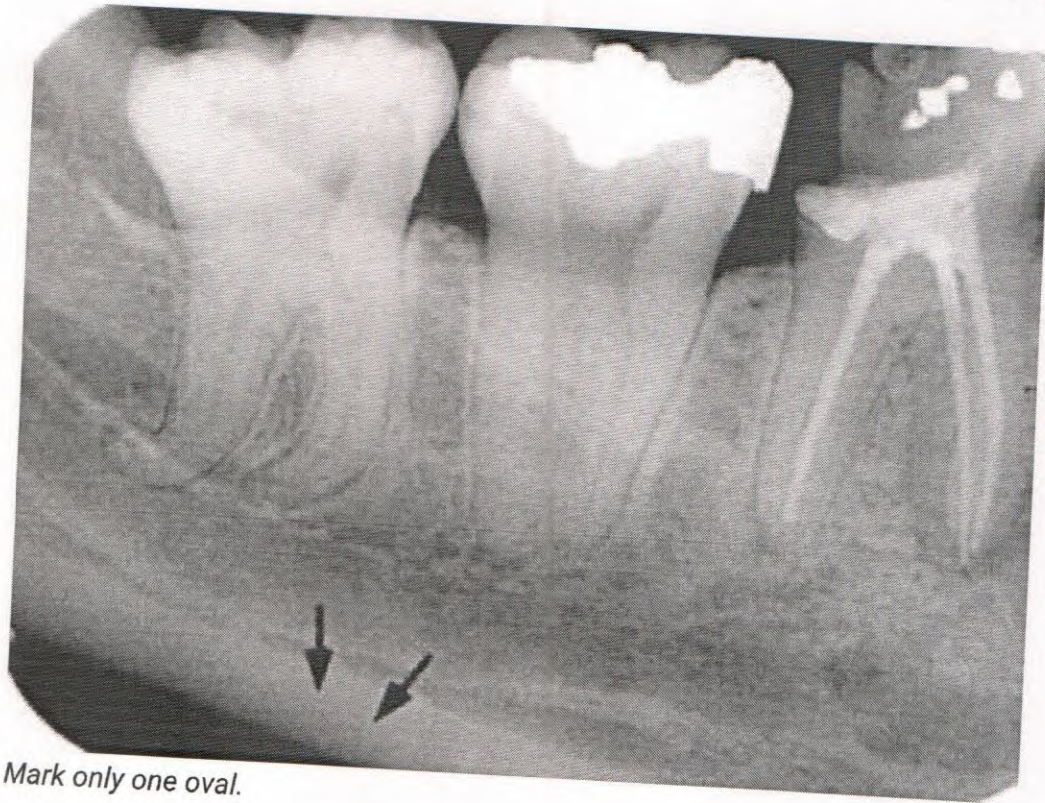

Mark only one oval.

- ☐ Inferior border of the mandible
- ☐ Mandibular canal
- ☐ External oblique ridge
- ☐ Mylohyoid ridge

(Signature)
(Dr.D.Gopalakrishnan)

Dean

Dr.D.Y.Patil Dental College & Hospital
Dr.D.Y.Patil Vidyapeeth
(Deemed to be University)
Pimpri, Pune- 411018.
Maharashtra, India

29. Identify the structure marked by white arrow *

1 point



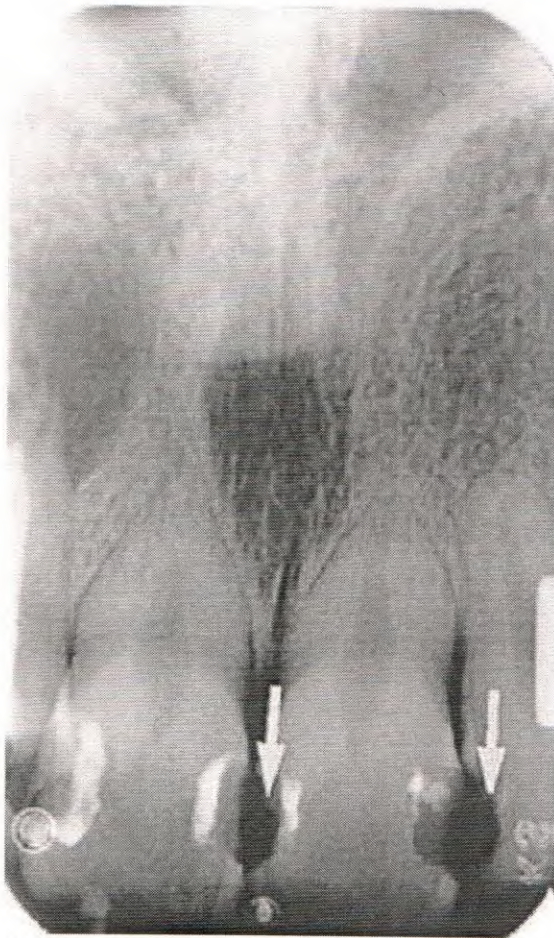

Mark only one oval.

- ☐ Stainless steel crowns
- ☐ Composite restorations
- ☐ Porcelain Crowns
- ☐ Orthodontic appliances


(Dr.D.Gopalakrishnan)
Dean
Dr.D.Y.Patil Dental College & Hospital
Dr.D.Y.Patil Vidyapeeth
(Deemed to be University)
Pimpri, Pune- 411018.
Maharashtra, India

30. Identify the appearance seen in the radiograph *

1 point



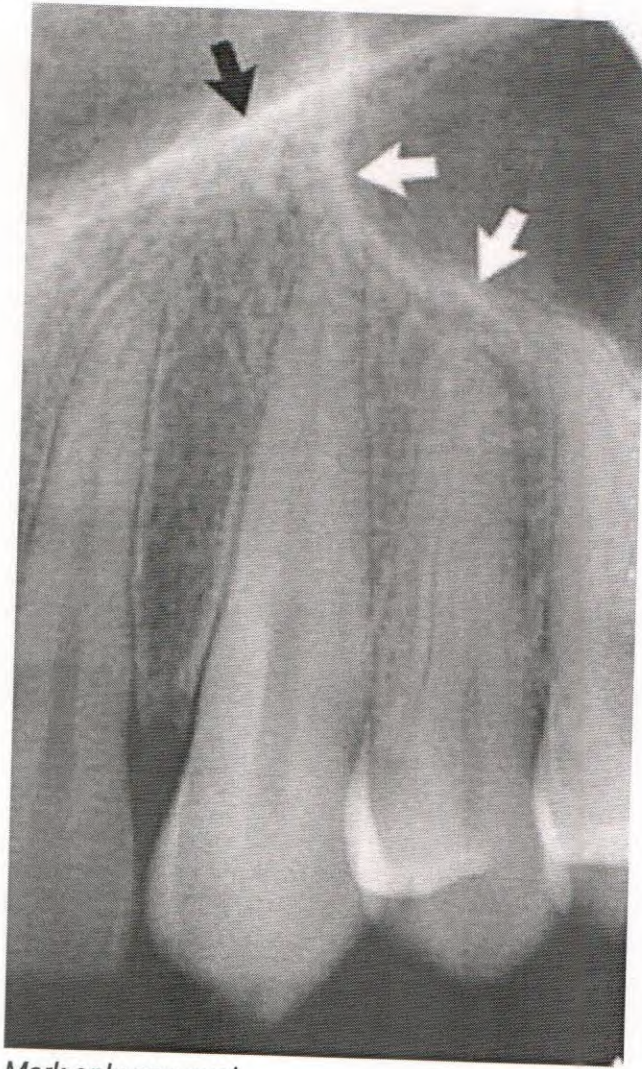

Mark only one oval.

- ☐ Y-line of Ennis (Inverted Y)
- ☐ Tennis racket appearance
- ☐ Soap bubble appearance
- ☐ Honey-comb appearance


(Dr.D.Gopalakrishnan)

Dean
Dr.D.Y.Patil Dental College & Hospital
Dr.D.Y.Patil Vidyapeeth
(Deemed to be University)
Pimpri, Pune- 411018.
Maharashtra, India

This content is neither created nor endorsed by Google.

Google Forms

1 Credit
Point

DR. D.Y. PATIL VIDYAPEETH, PUNE
(Deemed to be University)
(Re-accredited by NAAC with a CGPA of 3.64 on a four point scale at
'A++' Grade)
An ISO 9001:2015 and 14001:2015 Certified University)

DPU

Value-Added Course

Department of Oral Medicine and Radiology

Dr. D. Y. Patil Dental College and Hospital, Pimpri, Pune.

Under Institutional IQAC Initiative

CERTIFICATE OF ATTENDANCE

has attended the Value-added course conducted on topic-"**Radiograph tracing of a full mouth Intra-Oral Periapical View (IOPA) set**" organised by the Department of Oral Medicine and Radiology, Dr. D.Y. Patil Dental College and Hospital, Pimpri, Pune.


Dr. Sunil Mishra
Professor & Head

Department of Oral Medicine and Radiology

Dr. D. Gopalakrishnan
Dean

Dr. D. Y. Patil Dental College & Hospital,
Pimpri, Pune



DR. D. Y. PATIL DENTAL COLLEGE & HOSPITAL

DR. D. Y. PATIL VIDYAPEETH, PUNE

(Deemed to be University)

(Accredited by NAAC with a CGPA of 3.64 on a four-point scale at 'A++' Grade)
(An ISO 9001: 2015 Certified University)

Ref. No: DYPDCH/ 1113 /2024

Date: 01/01/2024

DEPARTMENT OF ORAL MEDICINE AND RADIOLOGY

Value-added Course Report

Department of Oral Medicine and Radiology has successfully conducted a Value-Added Course for 3rd Year BDS students. The course was conducted from 01/01/2024. It was conducted on every Saturday from 2:00 pm - 4:00 pm with total 16 hours (Theory:8 hours, Practical:8 hours). The predefined theory lectures and practical exercises were conducted successfully for the winter Batch. All the students successfully completed this course and they have expressed that they were proficiently benefitted from this value-added course. The course has begun and will be completed on 24/02/2024.

Third-Year In-charge

DR. TRUPATI GAIKWAD

Head of Department

DPU

Oral Medicine and Radiology
Dr D Y Patil Dental College &
Hospital, Dr D Y Patil Vidyapeeth
Pimpri, Pune-18

Dean

(Dr.D.Gopalakrishnan)
Dean

Dr.D.Y.Patil Dental College & Hospital
Dr.D.Y.Patil Vidyapeeth
(Deemed to be University)
Pimpri, Pune- 411018